

DERMATOFIBROMA



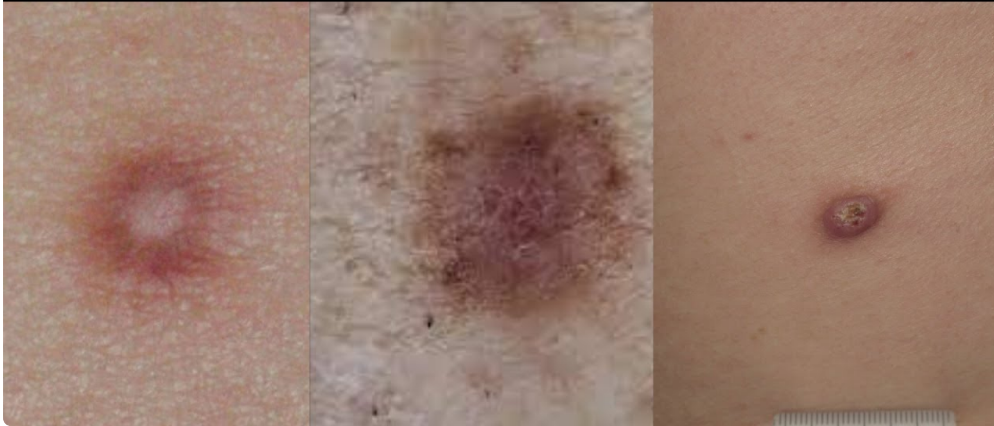

Cherry Angiomas Atlanta, Ga This may make its appearance even worse and could bring about scarring. If you want to remove a cherry angioma, it is best to seek expert help. Getting rid of cherry angiomas at home is not safe or recommended.

Exactly how costly is it to get rid of a cherry angioma?

Price of elimination can vary from \$& #x 24; 200 to & #x 24; 400 for a session. A collection of them can usually be treated in one session. Cherry angiomas can be gotten rid of making use of a few usual techniques. It normally just takes one therapy to get [Cryosonic non-invasive blemish removal](#) rid of them.

MALIGNANT SKIN LESIONS



Skin cancer is the most common form of cancer and has three common presentations: basal cell carcinoma (BCC), squamous cell carcinoma (SCC), and melanoma.



	 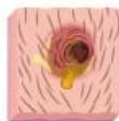  Basal Cell Carcinoma (BCC)	Squamous Cell Carcinoma (SCC)	Melanoma
What Is It	- Occurs when the skin's basal cells mutate - Basal cells are found at bottom of epidermis and create new skin cells. - Majority of skin cancer cases are BCC.	- Occurs when the skin's squamous cells mutate - Squamous cells make up the middle and outer layers of the skin. - SCC can spread to lymph nodes, if left untreated.	- Occurs when the skin's melanocytes mutate - Melanocytes produce melanin. - Rarest and most serious type of skin cancer, since it can grow quickly and is more common to metastasize
Typical Appearance	- A brown, black, or blue lesion with darkened areas or with an elevated, undefined border - A flat, scaly patch - A waxy lesion with an undefined border	- Scaly red patches - Open sores - Raised, thickened or wart-like skin - Lesions that crust over, ooze pus, and easily bleed	- Undefined colors and borders, such as varying tones of black, brown, tan, white, gray, red, pink, or blue - Varying size over time
Risk Factors	- UV radiation exposure, such as chronic sun exposure or use of tanning beds - History of sunburns - Radiation therapy - Lighter skin complexion - Family history of skin cancer - Certain immune-suppressing medications		

Cherry angiomas are identified by their brilliant red pigmentation, looking like a bead of blood or a ruby. They are typically little, commonly no bigger than a pencil eraser, and can be flat or somewhat increased. We are dedicated to supplying every one of our clients with compassionate, personalized care and impressive outcomes. While research is continuous, the specific root cause of cherry angiomas is presently unidentified.

Cherry Angiomas Elimination In Naples, FL

- Medical therapies exist which produce higher possibilities of developing cherry angiomas.
- Many people fret when brand-new red places appear on the body or face, however cherry angiomas are common and seldom signal a severe condition.
- Only skilled physician need to utilize these methods.

Seeing any unusual mark on the skin, it is only all-natural to question what it is and what it could indicate.

Actually, it's the feared C word that people fear one of the most. Things regarding moles and marks on the skin is that they are frequently a really all-natural part of being human. Red moles, better called angiomas, are generally absolutely nothing to bother with. However, due to the fact that they can be cosmetically aggravating, it doesn't harmed to see your skin doctor concerning removing the growth.

Is Therapy Required?

Management of cherry angiomas includes various modalities such as curettage, laser, and electrosurgery [14, 15] In our person, treatment was performed with carbon dioxide laser treatment and cryotherapy every 2 weeks. After 2 months of treatment, the person's scalp sores and pruritus had actually nearly entirely settled. Cherry angiomas are benign and usually don't pose any kind of wellness threat. The majority of people look for elimination for aesthetic reasons, specifically if they appear in obvious places or rise in number. Most insurance companies consider treatment of cherry angiomas to be aesthetic and not a covered benefit. Any person that wants to undergo a cherry angioma elimination for aesthetic factors ought to consult their physician to talk about the choices. These benign tumors belong to maturing and tend to raise in number as a person ends up being older. Cherry angiomas experience steady adjustments in shade and size throughout different phases of life. Cherry angiomas are quickly removed, however insurance considers this cosmetic unless they are swollen, inflamed or scientifically questionable. Some Cherry angiomas may re-grow after removal, yet the majority of do not. I have several techniques that I use to eliminate these growths. I try to select a technique that gives the most effective aesthetic result for each development depending upon its dimension and place. Patients can choose therapy as a choice when they intend to enhance their look or when their skin places bleed commonly. That's why it's much safer and much more reliable to see a health care expert for removal. They can handle it in a way that fits and reduces dangers. Cherry angiomas often create lots of people to fear that they are developing skin cancer or one more problematic problem. At Medical Dermatology Specialists, we take all of our people' worries seriously due to the fact that we understand that brand-new developments can be terrifying. A cherry angioma is a noncancerous, benign skin development comprised of capillary. These growths are relatively usual and can appear most anywhere on the body. Medical professionals receive specialist training to get rid of skin growths, and they do so in sterilized atmospheres using clean and sterile tools. Physicians likewise suggest seeking medical interest if the angioma begins to hemorrhage, feel unpleasant, or adjustment in appearance. Those that desire to have a doctor remove the sores for aesthetic purposes must set up a consultation and examine their choices. It is uncommon for children to create these noncancerous sores. Cherry angiomas most typically appear in middle-aged adults. Hormonal fluctuations in the body cause the growth of brand-new cherry angiomas while additionally escalating the look of existing ones. If the appearance is difficult, seeking specialist treatment is a choice. Nevertheless, there is no real demand to obtain them gotten rid of unless they are hemorrhaging or agonizing. Nevertheless, one exception is when a purpuric halo borders an angioma. This light red or purple shade bordering the angioma could show key systemic amyloidosis, according to a research released in 2018. Amyloidosis is a rare yet significant condition that results when the healthy protein amyloid accumulates in organs and creates their functioning to decrease. If you see a halo around an angioma, speak to your physician.