

What's A Dermatofibroma? Therapy is unnecessary but these developments can be cosmetically concerning. Surgical excision is very efficient at getting rid of dermatofibroma though it carries a high chance of scarring. Other therapy methods have actually been used efficiently but complete resolution of the lesion is uncommon and reoccurrence prevails. Mostly all grownups have moles-- level or slightly elevated round places.

Will insurance coverage cover dermatofibroma removal?

Insurance policy does not cover mole elimination for cosmetic reasons. However, if a doctor identifies a mole to be suspicious for growth of skin cancer, insurance coverage will generally cover all or part of the removal cost. GoodRx Friend: Head to toe benefits. One low regular monthly price.

Diagnosis

DFs are believed to be brought on by injury to the skin such as an insect bite, therefore why extra usual on limbs. Interestingly, they are not seen on the face really often. DFs must not expand much as a result, if you discover your DF to be raising in dimension it must be examined. [newline] Dermatofibroma is a benign (non-cancerous) growth that generally appears as a small, strong bump on the skin. They are usually brownish or red in colour and can appear anywhere on the body yet are most typically discovered on the legs. A dermatofibroma is a small, firm, reddish-brown bump that generally shows up on your legs. It has nerves and capillary, so it can hemorrhage if it's harmed, like if you cut over it.

- Dermatofibromas are singular tumors of the skin It is usually located over the reduced legs or an additional extremity, and happens most generally in middle-aged people.
- Small glands in your neck, underarms, or groin, called lymph nodes, belong to your body immune system.
- A 35-year-old lady provided with a slow-growing, dark brown lesion on the left knee of 2 to 3 years' period.
- Hudson loves what he does, and it reveals the min he strolls in the space.
- If it is problem or causing worry, the lesion can be gotten rid of operatively.

Unlike a mole, nonetheless, when a dermatofibroma is squeezed, it [Cherry angioma removal](#) dimples given that it is linked to the skin beneath. When a mole is squeezed, it becomes more elevated from the skin surface. DF and its variations display a wide series of histopathological and scientific looks. His bedside way is matched with his clinical understanding and treatment. I just reviewed several of the previous testimonials, and I go to a loss for words how I can add anything more. The treatment I obtained was exceptional in my decades of interacting with clinical doctors. We supply a data source of descriptions from genuine medical professionals on a series of clinical topics.

Dermoscopic Attributes

Nonetheless, online tools are just a starting factor-- they do not replace medical care. In the vast bulk of instances, a dermatofibroma is harmless. Cryotherapy, cut biopsy and laser therapies are hardly ever completely effective. Analysis excision or skin biopsy is undertaken if there is an irregular attribute such as recent enlargement, ulceration, or asymmetrical frameworks and colours on dermoscopy.

Medical Discussion

A cellular histiocytoma is likewise extra frequent in males, and may occur not just on the extremities, including the hands and the feet, though this is most usual, however additionally on the face or the ears. It is distinct in its high reoccurrence rate in over a fourth of individuals, and may also technique, albeit rarely. One of the most regularly observed one is a reticular fine coloring at the periphery of the lesion with a main white location which seems a scar. Nevertheless, this might differ, from having a brown to white pigmentary network.

Difference Between Wart And Skin Tag



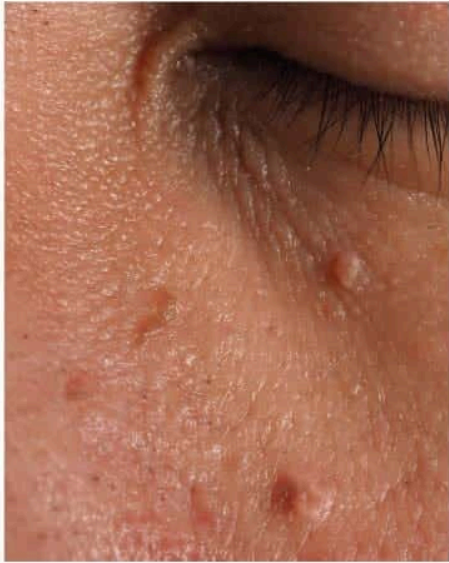

Wart

Warts are small and hard skin growths that occur on the skin.



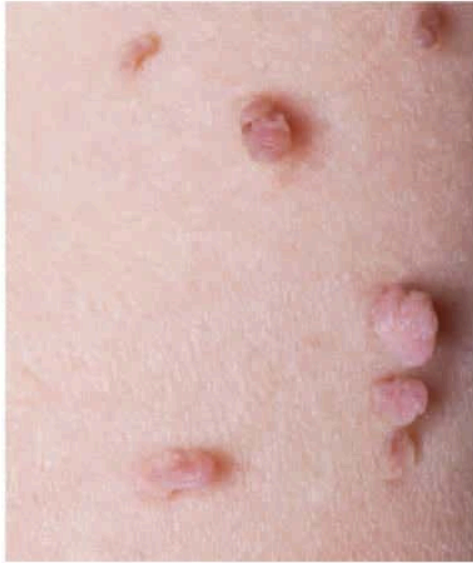

Skin Tag

Skin tags are brown, soft, small balloon-like skin growth.

